

Effect Of Vitamin C On Submandibular Salivary Gland Of Methotrexate Treated Rats

El Sayed G. Khedr,*Said M. Hany, ** And Abd Elhafez A. Soliman**

Departments Of Histology Faculty Of Medicine*
And Oral Biology Faculty Of Dentistry** Al Azhar Univeristy

Abstract

Introduction: chemotherapeutic drugs induce changes in parotid and submandibular salivary glands. Methotrexate, the widely used chemotherapeutic drug decreases the gland weight, RNA and amylase content. Antioxidants protect the cells from oxidative stress of many chemicals directly by removing the free radicals.

Aim of work: The aim of this study was to examine the effect of vitamin C as an antioxidant on the salivary glands of rats treated with Methotrexate.

Materials and method: 50 healthy adult male albino rats were used in this study. Freely fed animals were divided into three groups, **Group I**, the control group included 10 rats were intraperitoneally injected by 1 ml / Kg dose of sterile 0.9% NaCl for 4 weeks , **Group II**, the Methotrexate treated group included 20 rats were intrapretonially injected with 15 mg / Kg Methotrexate drug diluted in 0.95 NaCl day by day for four weeks and **Group III:** the Vitamin C and Methotrexate treated group included 20 rats received Vitamin C intramuscularly at the rates of 200 mg per kg body weight, once a day for four weeks before the intrapretonial Methotrexate injection of 15 mg/kg drug diluted in 0.9% NaCl day by day for two weeks. At the end of the experiment, rats were scarified, the Submandibular gland was dissected. For transmission electron microscopic examination (TEM) glutaraldehyde fixed fresh tissue was subjected to ultrastructural study by embedding in epoxy resin. Semithin sections were cut 1 μ m thick using ultra microtome and stained by Toluidine blue. The specimens were then retrimmed to the selected area and ultra thin sections (50 nm) were cut and processed for TEM examination.

Results: Examination of Submandibular gland of Methotrexate group showed loss of architecture of the gland with disarrangement of acini. Mucoserous cells showed marked swelling and altered secretory granules. Striated ducts showed marked decrease in mitochondrial number, basal cytoplasmic vacuoles and apical accumulation of granules in the cells. Vitamin C supplemented group showed marked improvement in cells of acini as well as cells of striated ducts, the number of vacuoles decreased and the number of mitochondria increased and secretory granules became normal.

Conclusion: vitamin C intake improves the architecture of acini, the degenerative changes, and increased cellular activity in salivary glands in rats receiving Methotrexate as a chemotherapeutic drug.

Introduction

Methotrexate is folic acid antagonist, and is considered to be one of the most important antimitotic or cytotoxic drugs. It is commonly used as a cancer chemotherapeutic drug. It has a wide therapeutic use including, leukemia, psoriasis, non neoplastic skin diseases ,and has been employed as immunosuppressive agent in many diseases and in organ transplantation. It binds to dihydrofolate reductase, resulting in a decreased pool of reduced folic co-enzymes. necessary for nucleic acid

synthesis. In the oral cavity, Methotrexate has been reported to increase whole saliva albumin concentration (Izutsu *et al.*, 1981), decrease the buffer capacity of saliva (Schum *et al.*, 1979), and decrease the output of salivary IgA (Courts and Mueller, 1983) in patients undergoing treatment for systemic diseases affecting normal as well as diseased cells. In animal studies, Methotrexate has been demonstrated to cause doserelated histopathological alterations of rat salivary glands, including

vacuolization and swelling of both acinar and duct cells, and a reduction in secretion granules (Romaniuk *et al.*, 1983). Recently much public and scientific interest has been directed toward the molecules that protect from any free radicals or antioxidants. They protect the cells from oxidative stress directly by removing the free radicals in a scavenge manner or by promoting the activity of free radical eliminating enzymes. Vitamin C (ascorbic acid) is one of the most available potent water soluble antioxidant agents (Block, 1991). It is believed to be involved in the vital antioxidant processes in human. It can counteract the damaging effect of oxygen in the tissues. Free radicals can induce local injury by reacting with lipids and nucleic acids leading to membrane damage and generation of lipid peroxide (Bulger, 1998).

Material And Methods

50 healthy mature male albino rats were utilized in this study. Their age was about five months and their body weight ranged from 200 – 250 grams. Animals received food and water ad libitum. Animals were divided into three groups: **Group I:** The control group, 10 rats were intrapretonially injected by 1 ml / Kg dose of sterile 0.9% NaCl through the time of the experiment. **Group II:** Methotrexate treated animals: included 20 rats were intrapretonially injected with 15 mg / Kg Methotrexate drug diluted in 0.9% NaCl day by day for four weeks. **Group III:** the Vitamin C and Methotrexate treated group included 20 rats received Vitamin C intramuscularly at the rates of 200 mg per kg body weight, once a day for four weeks according to kraoze *et al.*, (2002) before the intrapretonial Methotrexate injection of 15 mg/kg drug diluted in 0.9% NaCl day by day for two weeks This dose was based upon a study of (Branski *et al.*, 1979) and (Kedziora *et al.*, 2003). The used chemotherapeutic drug was in the form of Methotrexate sodium. The used rat dose was equivalent to 0.250 mg /kg body weight calculated according to Paget's formulae (1964) and Kedziora *et al.*, (2003). The duration of the experiment was two weeks, the maximal rat survival time.

Histological examination:

At the end of the experiment, rats were scarified, the Submandibular gland of both sides was dissected using the Stereomicroscope and immediately fixed for transmission electron microscopy, in 2.5% glutaraldehyde at 40 c° for 2 hours, rinsed with cacodylate buffer solution and post fixed in 2% osmium tetroxide with cocodylate buffer solution at 40C for 2 hours. The specimens were, then dehydrated in graded concentrations of ethanol and embedded in epoxy resin. The blocks were trimmed under the binocular microscope with a razor blade to a truncated cone, Semi thin sections were cut one um thick using ultra microtome by the aid of glass knives. The semithin sections (one um thick) were stained by Toluidine blue and examined for general orientation with light microscope. The specimens were then retrimmed to the selected area and ultra thin sections (90 nm) were cut and picked up on copper grids. Ultrathin sections stained with uranylacetat and lead citrat and tannic acid were examined with (T.E.M.) Drury and Wallington (1980).

Results

Microscopic examination of semithin sections of submandibular gland of control group revealed that the stroma was composed of well developed connective tissues capsule, which sends septa dividing the parenchyma into lobes and lobules of secretory mucoserous acini (fig.1). With TEM Striated ducts predominate the duct system and were interspersed among the secretory acini. Also, Myoepithelial cells were seen inbetween the acini (fig.7). mucoserous acini were spherical in shape and composed of pyramidal shaped cells surrounding a narrow lumen and contained round and flat dark nuclei that located in the basal third of the acinar cells (Fig.1&6). However the striated ducts were lined by single layer of low columnar cells with centrally located oval nuclei and possessing clear basal striation of elongated mitochondria located inbetween the basal cell membrans infoldings (Fig.12). Examination of Submandibular gland of Methotrexate group showed loss of architecture of the gland with

disarrangement of acini (Fig.2, 3, 8 &9). Both cells of mucoserous acini showed marked swelling and altered secretory granules. (Fig.16 &17). The presence of abnormal large cells in submandibular glands with faint vacuolated cytoplasm and large atypical nuclei were observed. (Fig.9.).The number of ducts as well as myoepithelial cells in the methotrexate treated group was apparently numerous (Fig.2, 7, & 9). Striated ducts showed

marked decrease in mitochondrial number, basal cytoplasmic vacuoles and apical accumulation of granules in the cells (Fig.3,13&15). Vitamin C supplemented group showed marked improvement in cells of acini as well as cells of striated ducts(Fig.4,5,10&11), the number of vacuoles decreased and the number of mitochondria increased and secretory granules became normal (Fig 14).

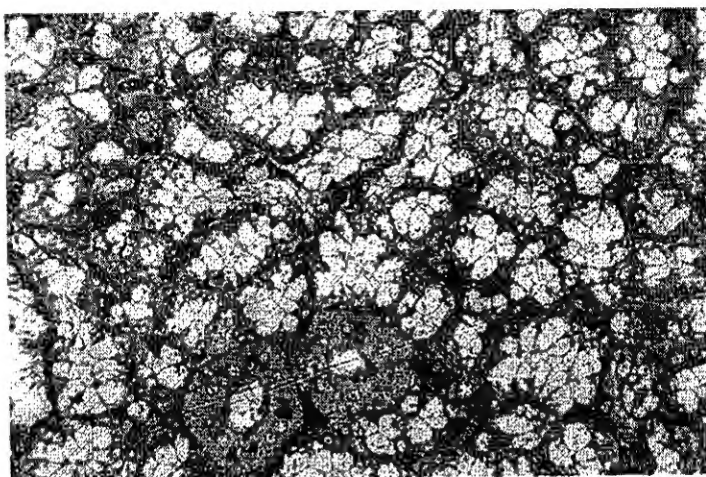

Fig. (1) Semithin section of submandibular gland of control group showing normal mucoserous acini and striated ducts. (Toluidin blue x 400)

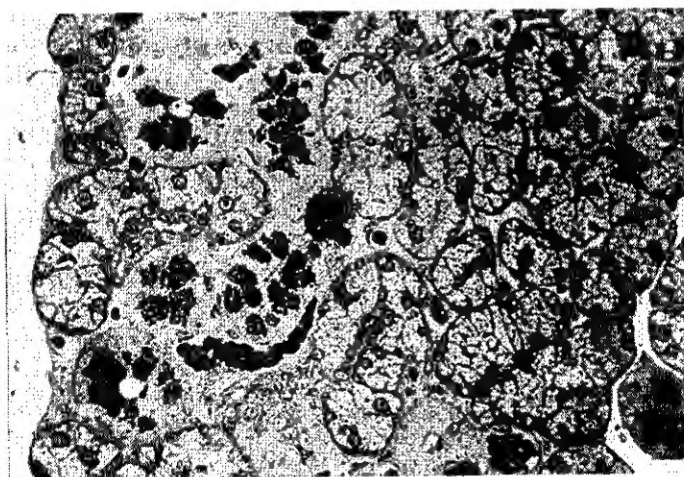

Fig. (2) Semithin section Submandibular gland of Methotrexate group showing loss of gland architecture, swelling of mucoserous acini and accumulation of granules in the cells of striated ducts. (Toluidin blue x 400)



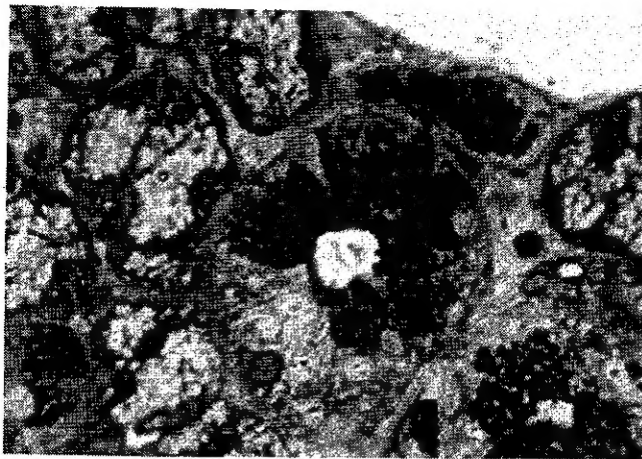

Fig. (3) Semithin section of Submandibular gland of Methotrexate group showing swelling of mucoserous acini and accumulation of granules in the cells of striated ducts. (Toluidin blue x 1000)

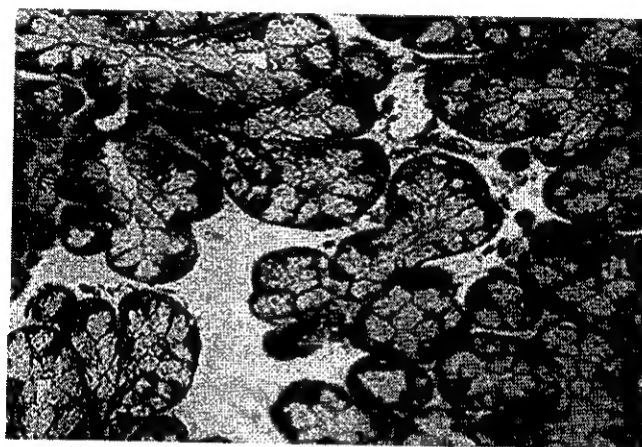

Fig. (4) Semithin section of vitamin C supplemented group showing improvement of architecture of acini and accumulation of granules in the cells of striated ducts. (Toluidin blue x 400)

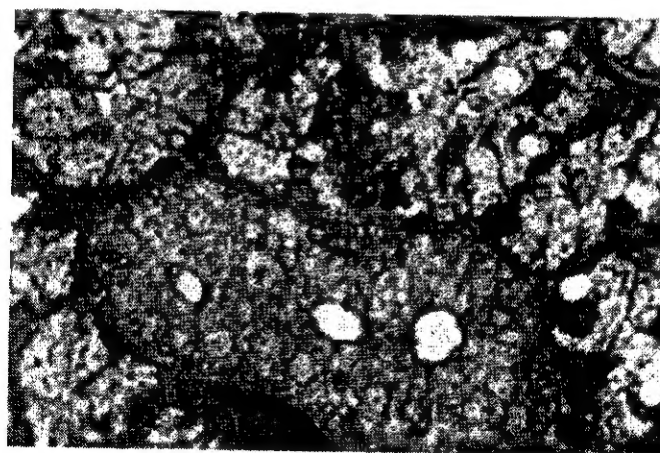

Fig. (5) Semithin section of vitamin C supplemented recovery group showing improvement of acini and of striated ducts. (Toluidin blue x 1000)



2 microns
TEM Mag = 4000x

Fig.(6)E/M photomicrograph of submandibular gland of control group showing normal cells of mucoserous acini . serous cells are basal with rounded nuclei and dark secretory granules ,mucous cells are large with basal flat nuclei and crowded cytoplasmic mucus granules. (X 4000)



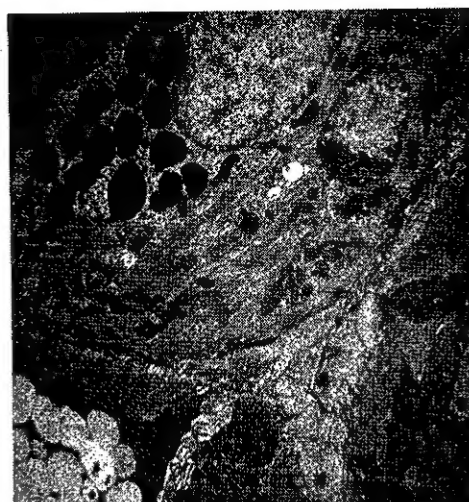

2 microns
TEM Mag = 4000x

Fig.(7) E/M photomicrograph of submandibular gland of Methotrexate group showing Myoepithelial cell inbetween mucus and serous cells . (X 4000)



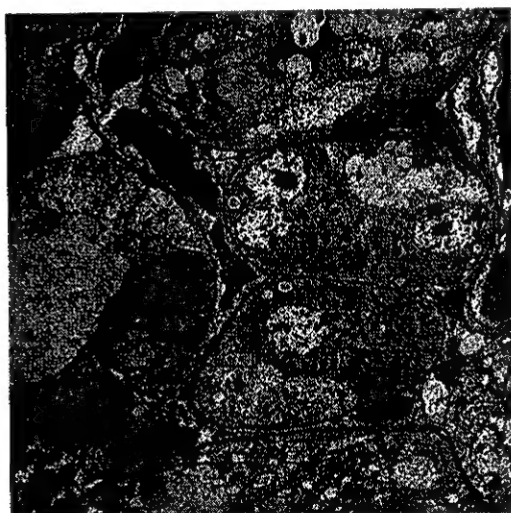

10 microns
TEM Mag = 2000x

Fig. (8) E/M photomicrograph of submandibular gland of Methotrexate group showing disarranged mucoserous cells with vacuolation . (X 2000)



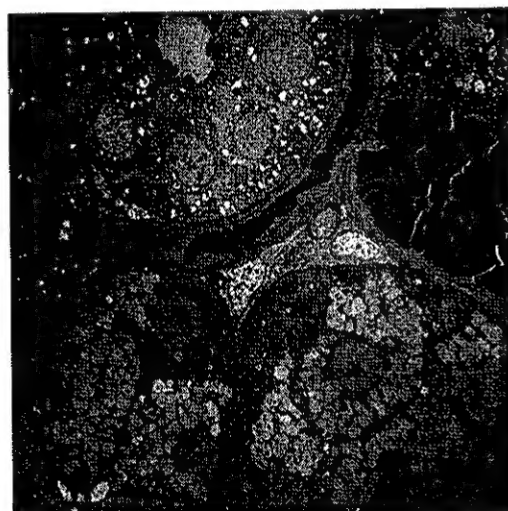

10 microns
TEM Mag = 2000x

Fig.(9) E/M photomicrograph of submandibular gland of Methotrexate group showing striated duct with vacuolation (arrow) middle B.V.and myoepithelial cells lower mucoserous cells with atypical nuclei and ultered secretion . (X 2000)

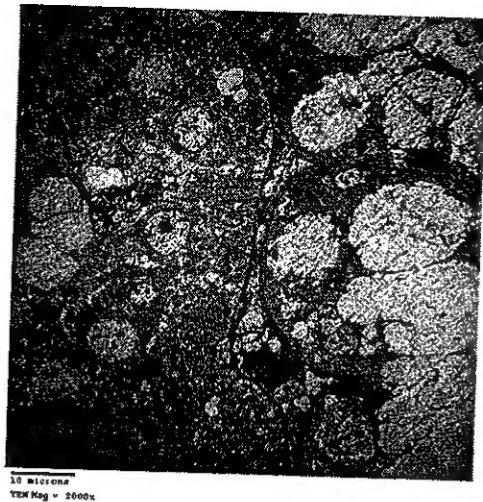

Fig. (10) E/M photomicrograph of submandibular gland of vitamin C supplemented group showing mucoserous cells with increased secretion and cells of striated duct with less vacuolation. (X 2000)

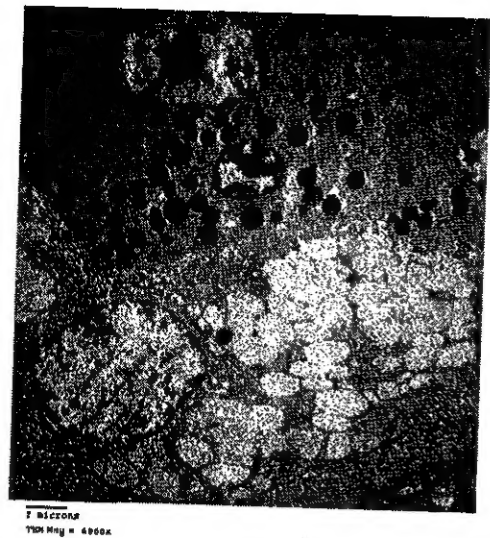

Fig. (11) E/M photomicrograph of submandibular gland of vitamin C supplemented group showing mucoserous cells with increased secretion. (X 2000)

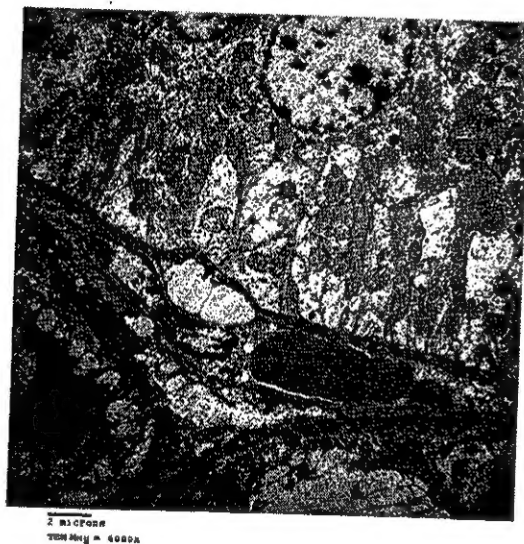

Fig. (12) E/M photomicrograph of submandibular gland of control group showing normal striated duct cells with normal elongated mitochondria arranged basal inbetween membrane infoldings. (X 6000)



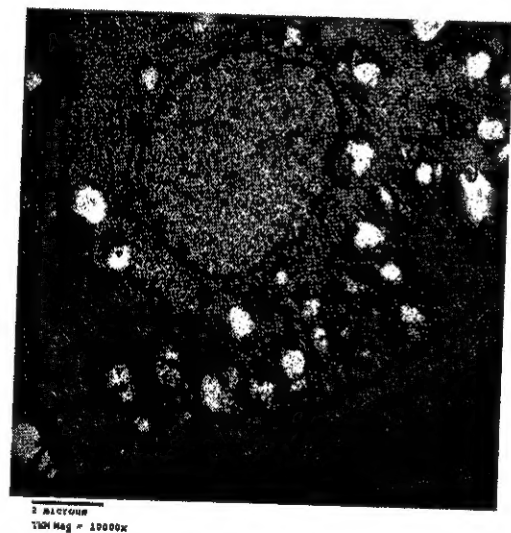

Fig. (13) E/M photomicrograph of submandibular gland of Methotrexate group showing striated duct cells with cytoplasmic vacuoles and few mitochondria. (X 2000)

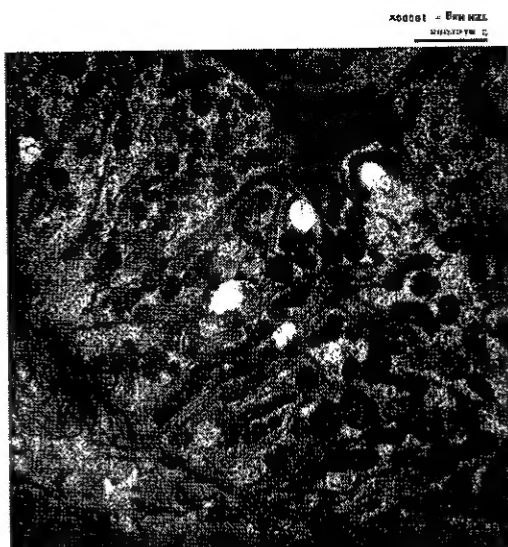

Fig. (14) E/M photomicrograph of submandibular gland of vitamin C supplemented group showing striated duct cells with normal mitochondria and minimal cytoplasmic vacuoles .
(X 8000)

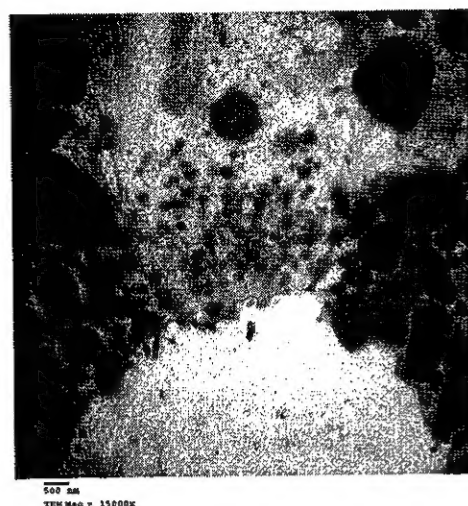

Fig. (15) E/M photomicrograph of submandibular gland of Methotrexate group showing the surface of striated duct cells with apical cytoplasmic granules in the center small immature granules and adjacent large mature granules.
(X 2000)

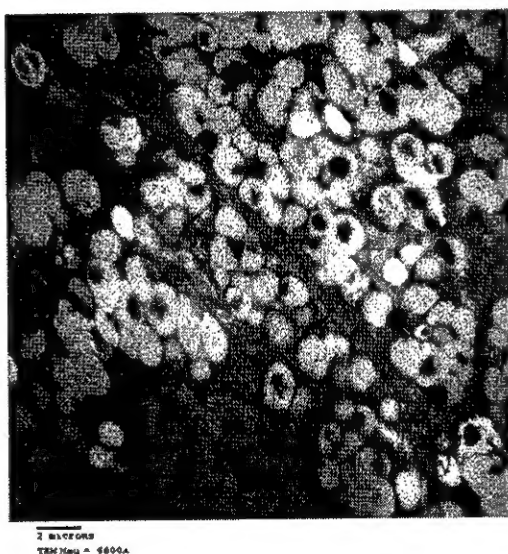

Fig.(16) E/M photomicrograph of submandibular gland of Methotrexate group showing mucous cells with vacuolation and altered secretion.
(X 6000)

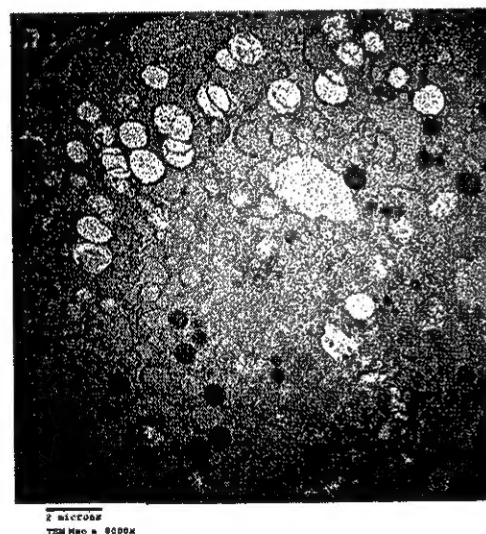

Fig.(17) E/M photomicrograph of submandibular gland of Methotrexate group showing serous cell with vacuolation and altered secretion.
(X 6000)

Discussion

In general, damage to the salivary glands is a well known sequela of chemotherapy in both human and experimental animals. Experimental data on the pathomechanisms of chemotherapy induced damage are still doubtful. In the present study the histological examination was focused on the submandibular gland, the common affected gland with chemotherapy in most reported researches. In the present study the semithin sections of rat submandibular gland treated with Methotrexate showed atrophy of the acini. Several investigators have reported similar toxic effects of Methotrexate on the gastrointestinal tract (Phillip *et al.*, 1950 and El Dareer *et al.*, 1981). Muller *et al.*, (2006) reported that major problems of chemotherapy are necrosis of salivary glands and taste disorders. Methotrexate treatment decreases food intake. Some investigations have demonstrated a relationship between diet and salivary gland function and (Schneyer and Hall, 1976; Johnson, 1982; Johnson and Sreebny, 1982). This was anticipated, since several investigators have reported local toxic effects of Methotrexate drug on the gastrointestinal tract (Phillips *et al.*, 1950 and El Dareer *et al.*, 1981). As atypical nuclei are reversible and could not be explained as a malignant change. Methotrexate affected the DNA content of gland cells. McBride *et al.*, (1987). McBride and Siegel (1988), found that Methotrexate decreased the rat submandibular salivary gland RNA and amylase content. Damaging of the salivary glands following Methotrexate treatment could be due to several distinct molecular mechanisms; the most important might be the free radical damaging effect. All cytotoxic drugs generate some free radicals which induce cell damage through the release of cytochrome C from mitochondria. Solary *et al.*, (2000) and Hsu (2006). Heaney *et al.*, (2008) reported that the mechanism for action of chemotherapy includes inhibition of protein kinase. Methotrexate ability to inhibit protein synthesis through depletion of folate co-factors can account for the defect in glandular secretion and failure of

performing the secretory activity of salivary glands may explain the cause of altered secretion and subsequent xerostomia with Methotrexate treatment Carolyn *et al.*, (2000).

The crowded number of ducts in the present investigation was more numerous and this might be due to the decrease in number of acini caused by early tissue atrophy which indicated the early effects of chemotherapy on the acinar cells. This finding was supported by Fajardo and Berthrong, (1981), which noted that duct cells was the last sensitive part of salivary gland to external stimuli. The loss of gland architecture, and dilatation of striated ducts suggested the pathological effects of chemotherapy on myoepithelial cells embracing them with failure of expelling the secretion into the oral cavity leading to xerostomia. Cutler *et al.*, 1974, reported that compression of secretory cells by myoepithelial cells possibly play a role in modification of salivary secretion as do in both acini and striated ducts. Striated ducts appeared studded with altered secretion, this stored secretion may be caused by changing in secretion chemistry rather than myoepithelial cell damage. Methotrexate treatment reduces the output of Na and Cl in submandibular saliva with no changes in K output. This was suggested by Thaysen *et al.* (1954), as a decreased rate of sodium transfer into the precursor solution and a defect in sodium reabsorption in the duct cells. The presence of large cells in submandibular glands was characterized by faint vacuolated cytoplasm and large atypical nuclei. The marked increase in the acinar cell size suggested being due to the beginning of healing processes and recovery of the glands. These results proposed the pathological effects cell organelles found basal and lateral to the nucleus specifically Golgi complexes causing a decrease in enzymatic activity at the basal cell membrane of acinar & ductal cells, surrounding basement membrane and myoepithelial cells embracing them. This suggestion has been supported by many investigators.

Vitamin C supplemented group

showed marked improvement in cells of acini as well as cells of striated ducts, the number of vacuoles decreased and the number of mitochondria increased and granules became normal. The antioxidant effect of vitamin C may prevent the release of harmful free radicals as well as of cytochrome C from mitochondria. Block, (1991). And Heaney *et al.*, (2008). Also, Ashour, (1998) reported that antioxidants improve the architecture of acini, the degenerative changes, with increased cellular activity. In conclusion the use of antioxidants like vitamin C could be used safely in large doses in cases of treatment with chemotherapy, as it decreases the side effects on salivary glands.

References

1. Ashour MA, (1998): long term effect of melatonin on submandibular salivary gland in old rats .Eastern mediterranean health J., 4(2) : 324- 331
2. Block G (1991) :Vitamin C and cancer prevention ,the epidemiologic evidence . Am j Clin Nut., 53 : 2705-2825
3. Branski D, Lebenthal E, Freeman AI, Fisher JE, Hatch TF, and Krasner J (1970): Methotrexate (MTX) Effect on Pancreatic Enzymes in Leukemic Mice, Dig Dis Sci., 24:865-871.
4. Bulger EM And Helton WS (1998) :Nutrient antioxidants in gastrointestinal diseases .gastroenterol Clin North Am., 27 :403
5. Corolyn R, Alan B, Dean PJ, Daniel PG, *et al.*, (2000) :Plasma Antioxidant status after high dose of chemotherapy a randomized trial of parenteral nutrition in bone marrow transplantation AM J OF Clin Nutr., 72(1) :181-189
6. Courts FJ and Mueller WA (1983): Suppression of Salivary IgA Secretion by Methotrexate, J Dent Res., 62:181, Abst. No. 102 (AADR).
7. Cutler LS, Chaudhry AP and Motes M (1974) : Alkaline phosphatase activity associated with the nuclear pore in normal and neoplastic salivary gland tissue. J Histochem Cytochem., 22(12):1113-7.
8. Drury RA and Wallington EA (1980): Carleton's histological techniques. 5th edition. Oxford University press London. 27.
9. El Dareer SM, Tillery KF and Hill DL (1981): Disposition of 5-Methyl-tetrahydrohomofolate and Methotrexate in Rats, Cancer Treat Rep., 65:101-106.
10. Fajardo LF and Berthrong M (1981): Radiation injury in surgical pathology. Part III. Salivary glands, pancreas and skin. Am J Surg Pathol., 5(3):279-96.
11. Heaney ML, Gardner JR, Karsavvas N, Golde DW, Scheinberg DA, Smith EA and Oconner OA (2008): Vitamin C antagonizes the cytotoxic effects of antineoplastic drugs. Cancer Res., 68 (19): 8031-8.
12. Hsu PC, Hour TC, Liao YF, Hun YC, Chang WH, Kao MC, Tsay GJ, Hung HC, Liu GY (2006): Increasing ornithine decarboxylase activity is another way of prolactin preventing methotrexate-induced apoptosis: crosstalk between ODC and BCL-2. Apoptosis., 11(3):389-99.
13. Izutsu KT, Truelove EL, Bleyer WA, Anderson WM, Schubert MM and Rice JC (1981): Whole Saliva Albumin as an Indicator of Stomatitis in Cancer Therapy Patients, Cancer, 48:1450-1454.
14. Johnson DA (1982): Effect of a Liquid Diet on the Protein Composition of Rat Parotid Saliva, J Nutr., 112:175-181.
15. Johnson DA and Sereebny LM (1982): Effect of Increasing the Bulk Content of the Diet on the Rat Parotid Gland and Saliva, J Dent Res., 61:691-696.
16. Kedziora-Kornatowska K, Szram S, Kornatowski T, Szadujkis-Szadurski L, Kedziora J, Bartosz G. (2003): Effect of vitamin E and vitamin C supplementation on antioxidative state and renal glomerular basement membrane thickness in diabetic kidney. Nephron Exp Nephrol., 95(4):e134-43.
17. Karaoz E, Gultekin F, Akdogan M, Oncu M, Gokcimen A. (2002): Protective role of melatonin and a combination of vitamin C and vitamin E on lung toxicity induced by chlorpyrifos-ethyl in rats. Exp Toxicol Pathol., 54(2):97-108.
18. McBride R K, Harper C and Siegel A (1987): Methotrexate-induced Changes in Rat Parotid and Submandibular Gland Function J. Dent Res. 66(9):1445-1448.
19. McBride RK and Siegel IA (1988): Effect of methotrexate on protein and amylase secretion by rat parotid and submandibular salivary glands Arch Oral Biol., 33 (4) : 245-249
20. Muller A, Landis BN, Platzbecker U, Holthoff V, Fransnelli J and Hummel T (2006) Severe chemotherapy-induced parosmia. Am J Rhinol., 20(4):485-6.
21. Paget GE and Barnes JM (1964) :Evaluation of drug activities and pharmacometrics toxicity test Acad.press.

- London and New York chap.6 :135
22. **Philips FS, Thirsch JB and Ferguson FC (1950):** Studies of the Action of 4-Aminopteroylglutamic Acid and its Congeners in Mammals, *Ann NY Acad Sci.*, 52:1349- 1359.
 23. **Romanuk K, Gavin JB and Adkins KF (1983):** The Effect of Methotrexate on Salivary Glands in the Rat, *J Dent Res* 62:678, Abst. No. 261 (IADR).
 24. **Schneýer CA and Hall HD (1976):** Neurally Mediated Increase in Mitosis and DNA of Rat Parotid with Increase in Bulk of Diet, *Am J Physiol.*, 230:911-915
 25. **Schum CA, Izutsu KT, Molbo DM, Truelove EL and Gallucci B (1979):** Changes in Salivary Buffer Capacity in Patients Undergoing Cancer Chemotherapy, *J Oral Med.*, 34:76-80.
 26. **Solary E, Droin N, Bettaieb A, Corcosl D, Biotrel MT and Garriodo C (2000):** Positive and negative regulation of apoptotic pathways by cytotoxic agents in hematological malignancies Leukemia, 14 : 1833-1849
 27. **Thaysen JH. Thorn NA. and Schwartz IL (1954) :** Excretion of sodium, potassium, chloride and carbon dioxide in human parotid saliva. *Am J Physiol. J.*, 178(1):155-159.

التاثير الواقي لفيتامين ج على الغدة اللعابية تحت فكية فى الفئران المعالجة بعقار الميثوتريكسات

السيد جلال السيد خضر* - سعيد محمود هانى* - عبد الحافظ الحسينى**

من قسمى الهستولوجي* و بيولوجيا الفم** بكليتى الطب البشرى و طب الاسنان بجامعة الازهر

الغدد اللعابية سريعة التاثر بالادوية المستخدمة فى علاج الاورام السرطانية وتهدف كثير من الابحاث الى محاولة تقليل الاثار الجانبية على نسيج الغدد اللعابية باستخدام الاغذية الطبيعية وبعض المواد المستخلصة منها ذات الفائدة وهى ماتعرف بمضادات الاكسدة . وقد هدفت هذه الدراسة الى اختبار التاثير الواقي لفيتامين ج على الغدد اللعابية تحت الفك بعد استعمال عقار الميثوتريكسات المضاد للسرطان وقد استخدم لذلك خمسون من ذكور الفئران البيضاء البالغة متوسطة الوزن 200 - 250 جم للفار قسمت الى مجموعات حقنت المجموعة الاولى تحت الجلد بمحلول ملح كلوريد الصوديوم 0.9 % (المذيب) يوميا طوال فترة التجربة واستخدمت كمجموعة ضابطة للمقارنة . بينما قسمت المجموعة الثانية والتي حقنت بمادة الميثوتريكسات بتركيز 15 مجم لكل كجم وزن داخل تجويف البريتون لمدة 15 يوما الى مجموعتين حقنت احدهما بفيتامين ج يوميا بالعضل بجرعة 200 مجم لكل كجم وزن لاختبار التاثير الواقي للفيتامين كمضاد للاكسدة على نسيج الغدة اللعابية بينما تركت المجموعة الاخرى بدون حقن بفيتامين ج . وبعد انتهاء مدة التجربة تم تخدير الفئران واستخراج الغدد اللعابية تحت الفك وتم اخذ عينات لتمريرها بالطريقة المعتادة لفحصها بواسطة الميكروسكوب الالكتروني النافذ. وقد أظهرت النتائج وجود تغيرات هستولوجية مختلفة مع استعمال الميثوتريكسات حيث اظهرت المجموعة المختبرة بالميثوتريكسات ضمورا بالغدة وقد صاحب ضمور الوحدات المفرزة بالغدة تغييرا فى طبيعة الافراز وشكله بالاضافة الى التغيير فى احجام الانوية و فقدان الشكل الهيكلي للغدة وظهرت بعض أماكن احتقان بالشعيرات الدموية فى النسيج , وقد اظهرت انابيب الغدة انتفاخا ملحوظا و نقصا فى السيتوبلازم وانكماشاً فى الانوية كما ظهرت فجوات داخل السيتوبلازم وكذلك نقصا فى عدد الميتوكوندريا بالخلايا . اما خلايا الوحدات المصلية فقد اظهرت تباينا فى الحجم بسبب انتفاخات فى السيتوبلازم وكذلك تباينا فى احجام الانوية : وقد لوحظ تحسنا متواضعا فى خلايا نسيج الغدة اللعابية حيث استعادت خلايا الغدة نشاطها فى صورة زيادة فى معدل افراز المخاط بالخلايا , وقد لوحظ التحسن ايضا فى خلايا الانابيب حيث اختفت الفجوات وزاد عدد الميتوكوندريا.